

上下消化道检查图例



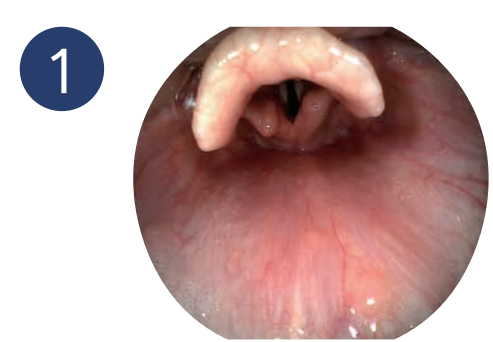

会厌部



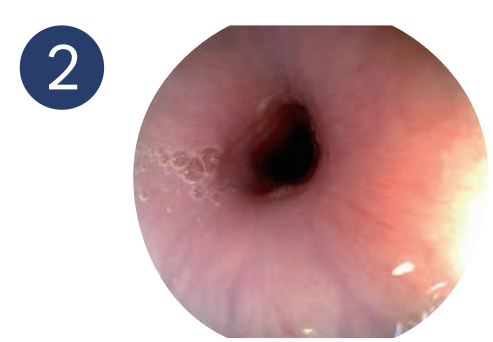

食管上段



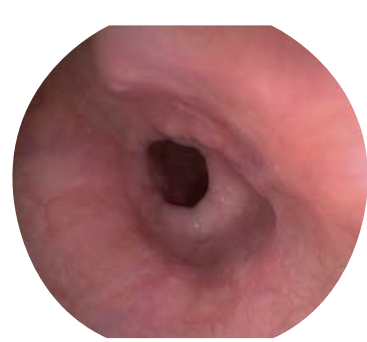

食管中段



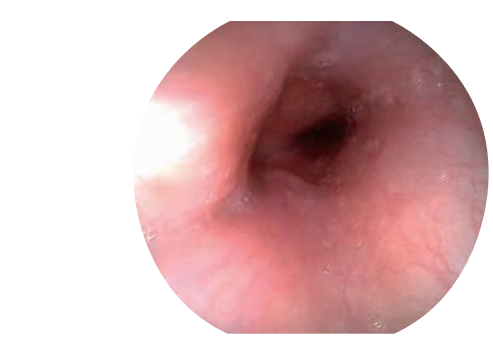

食管下段



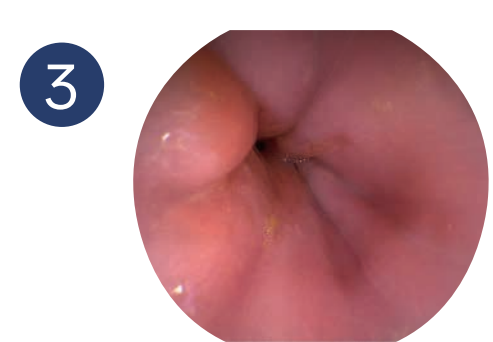

食道胃结合部



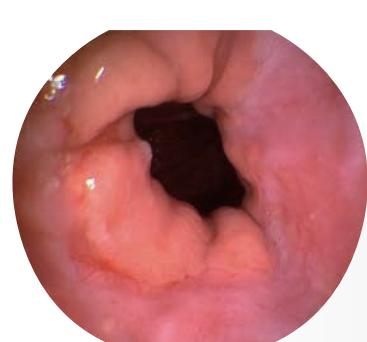

齿状线



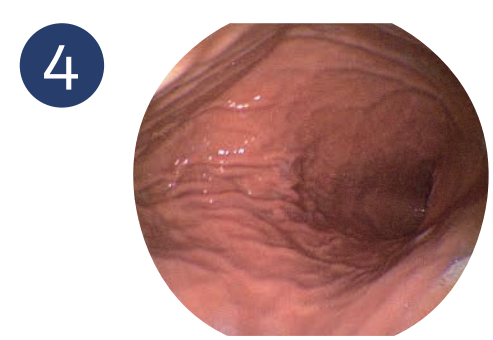

胃体上部



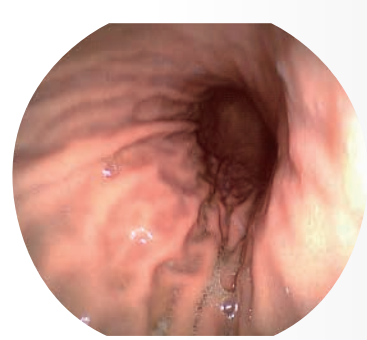

胃体中部



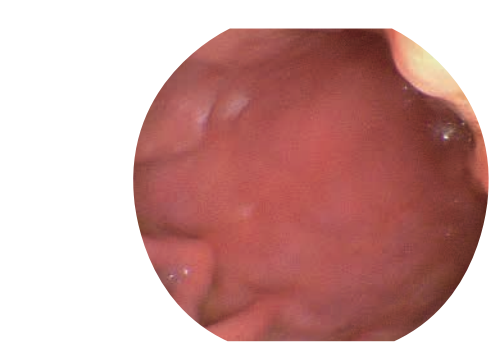

胃体下部



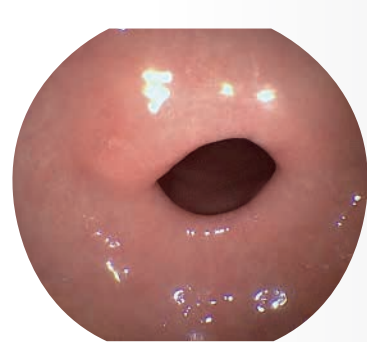

幽门部



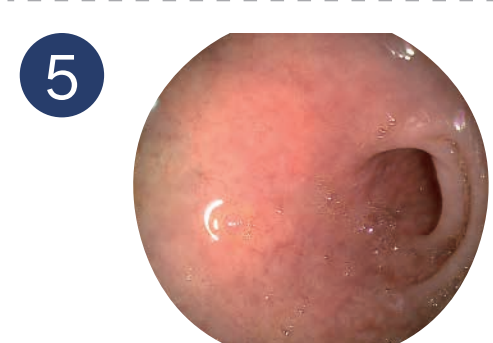

十二指肠球部



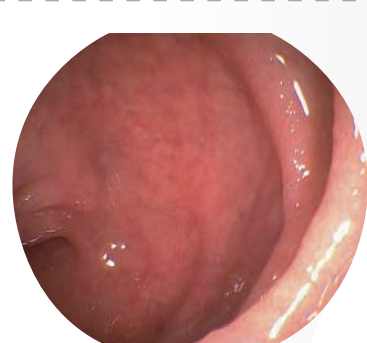

球降交界



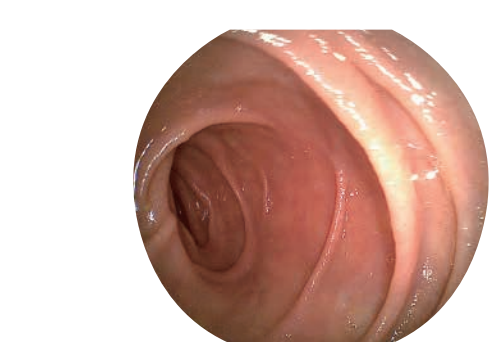

十二指肠降部



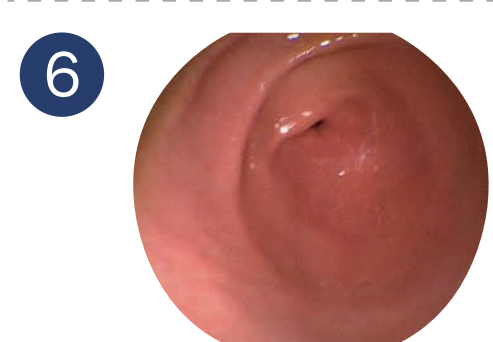

胃窦前壁



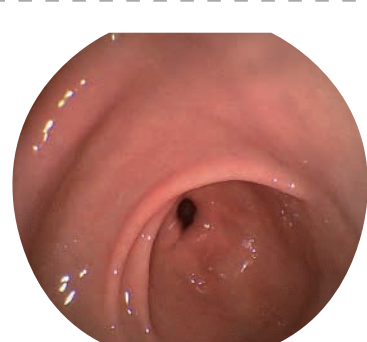

胃窦后壁



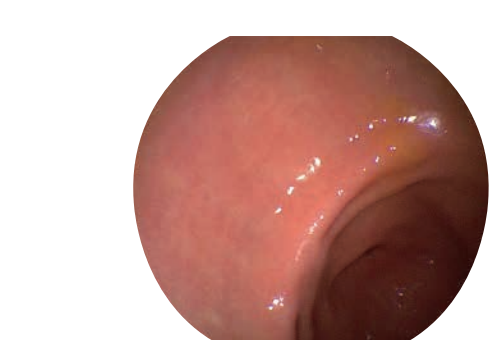

胃窦小弯



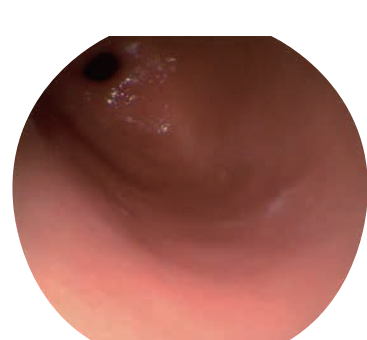

胃窦大弯



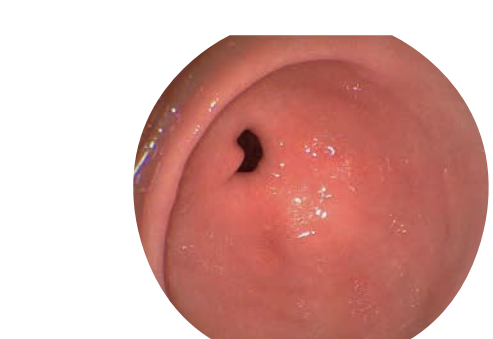

胃窦



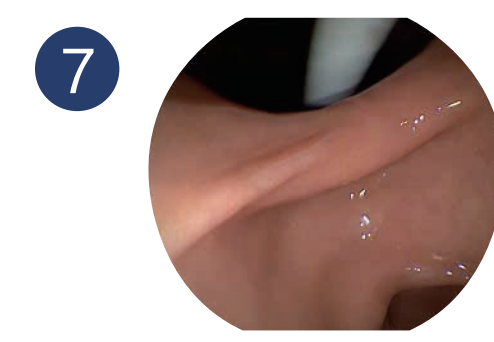

胃角前壁



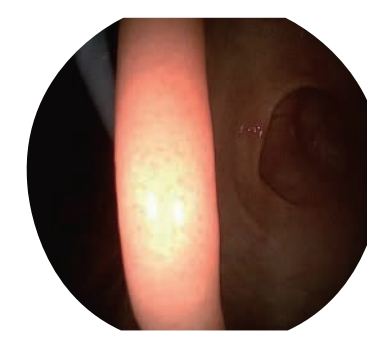

胃角



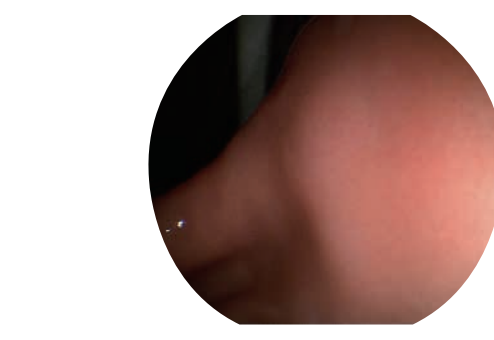

胃角后壁



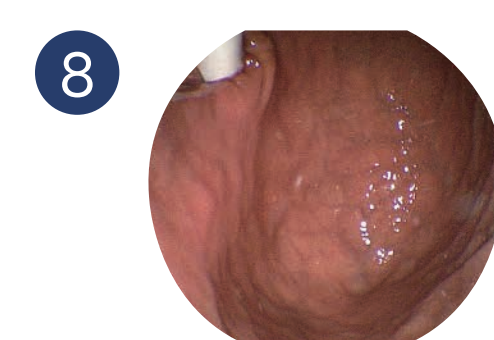

胃底



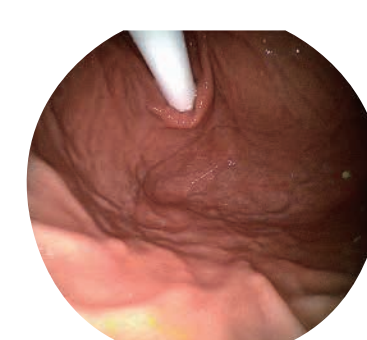

穹窿部后壁



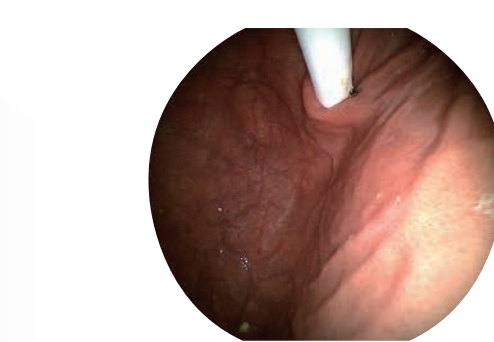

穹窿部前壁



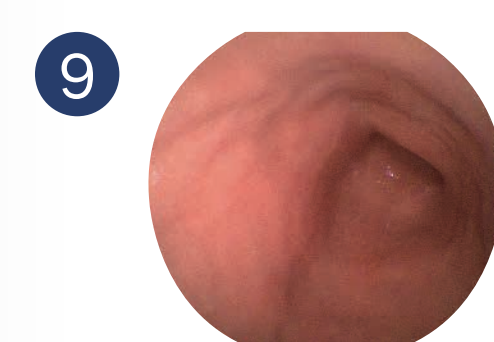

胃体下部前壁



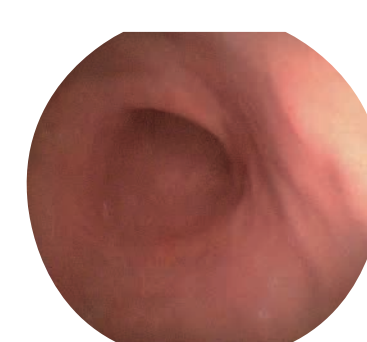

胃体下部后壁



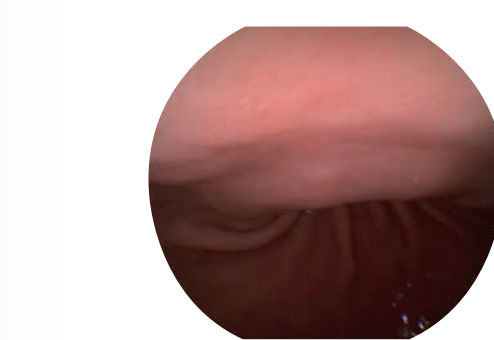

胃体下部小弯



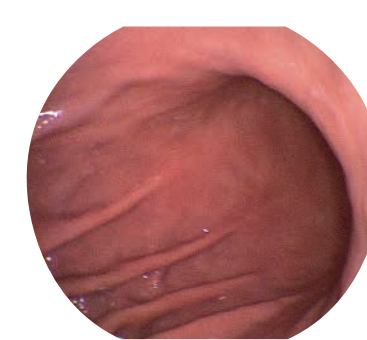

胃体下部大弯



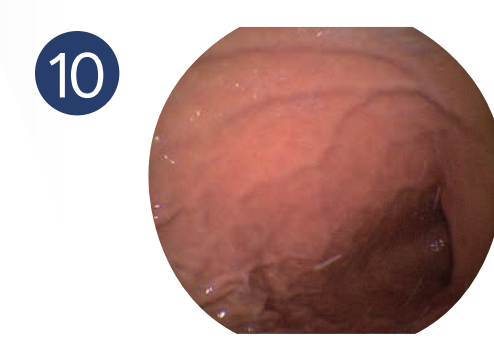

胃体中部前壁



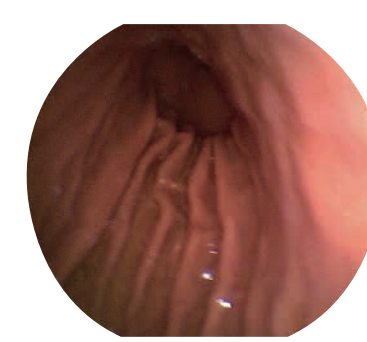

胃体中部后壁



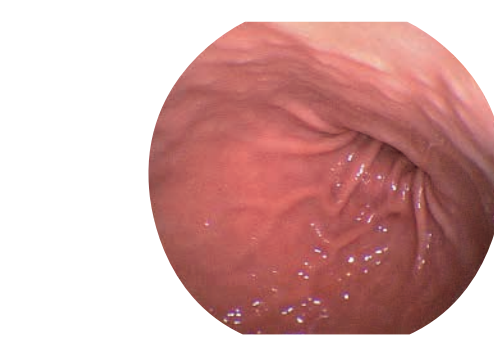

胃体中部小弯



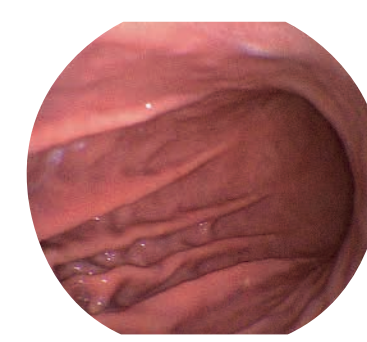

胃体中部大弯



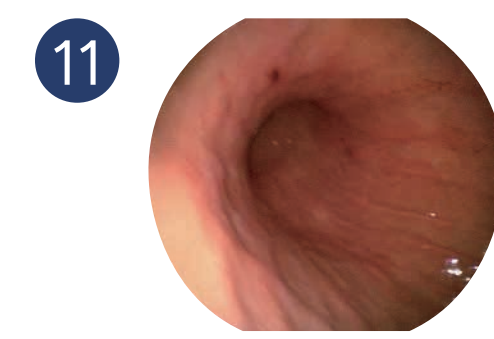

胃体上部前壁



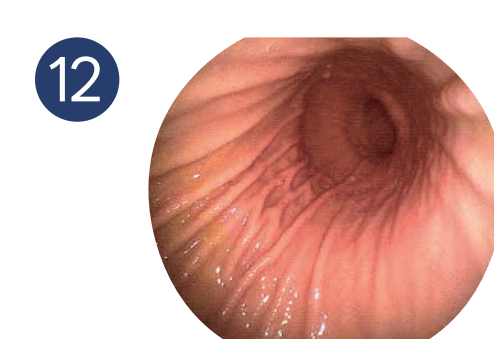

胃体上部后壁



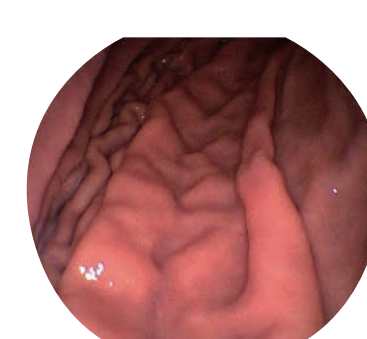

胃体上部大弯



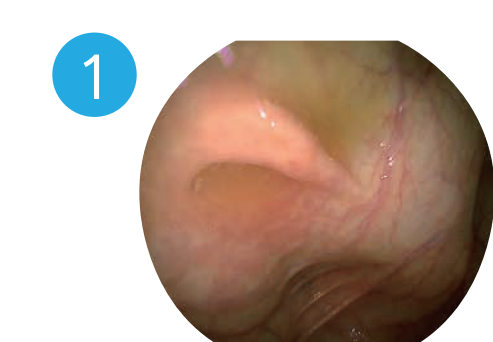

阑尾开口



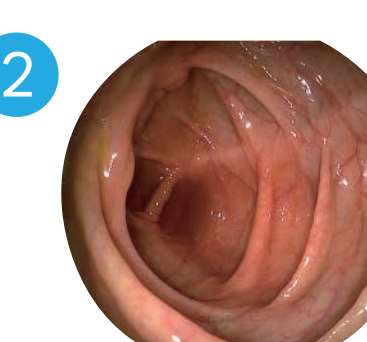

回盲部



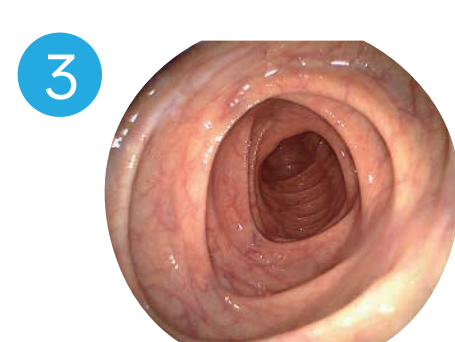

升结肠



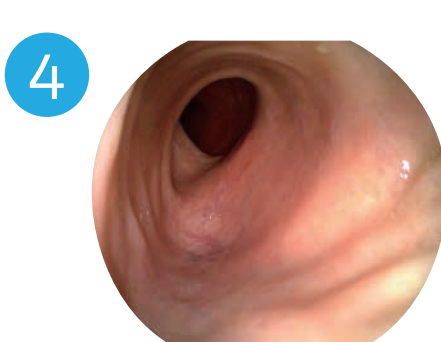

横结肠



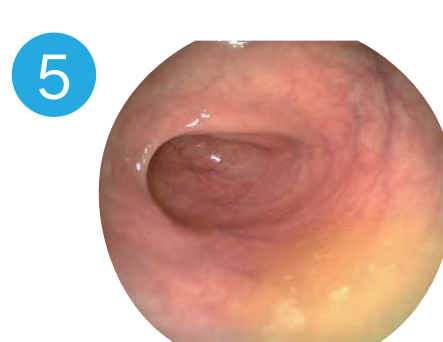

降结肠



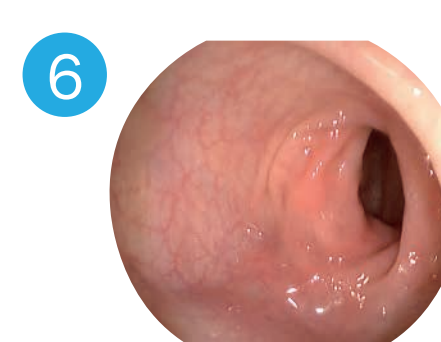

乙状结肠



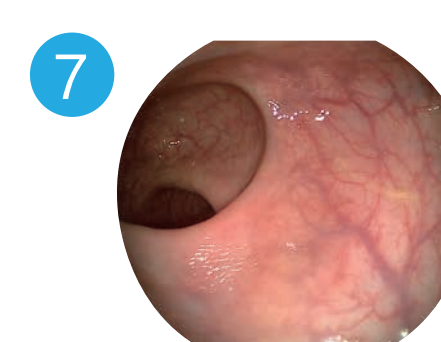

直肠



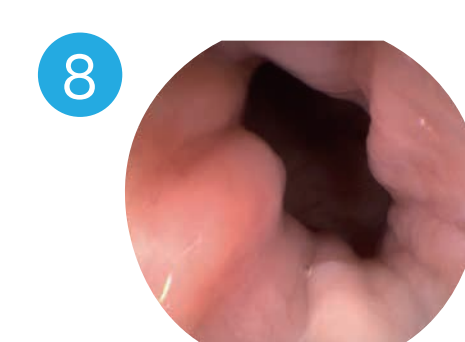

肛门口

岱川医疗(深圳)有限责任公司

DaiChuan Medical (Shenzhen) Co., Ltd.

深圳市生物医药创新产业园区1号楼401A2号

www.endofresh.com

图片提供: 首都医科大学附属北京友谊医院

使用器械: EndoFresh® 一次性消化内镜